Clinics in Oncology

9

Post-Transplant Lymphoproliferative Disorder after Lung Transplantation: The Portuguese Experience

Sara Campos Silva¹*, Nídia Caires¹, Nicole Murinello¹, Luísa Semedo^{1,2}, Aida Botelho³ and João Cardoso^{1,2}

¹Department of Pulmonology, Hospital de Santa Marta, Central Lisbon University Hospital, Portugal

²NOVA Medical School, Universidade Nova de Lisboa, Portugal

³Department of Hematology, Hospital de Santo António dos Capuchos, Central Lisbon University Hospital, Portugal

Abstract

Introduction: Post-Transplant Lymphoproliferative Disorders (PTLD) is a well-recognized and potentially fatal complication after solid organ transplantation. Reports of the incidence and characteristics of PTLD in Lung Transplant (LT) recipients are few, and risk factors and treatment approaches have been postulated, although more research is needed.

Methods: We report a retrospective analysis of patients who developed PTLD after lung transplant in the Portuguese lung transplant center between 2008 and 2018.

Results: Of 193 patients submitted to lung transplant five (2.6%) developed PTLD. At the time of LT, the mean age was 43.4 years (range, 20 to 63 yrs) and the median time between LT and PTLD diagnosis was 41 months (range, 8 to 120 months). All patients had reduction of immunosuppression at the time of diagnosis. Only one patient died four months after the diagnosis due to infectious complications.

Conclusion: Our small experience shows a variable sample, although with a trend to later occurrence. Despite treatment effectiveness is better in early stages, in our sample outcome remained well.

Keywords: Post-transplant lymphoproliferative disorders; Lung transplant; Epstein-Barr virus

OPEN ACCESS Introduction

*Correspondence:

Sara Campos Silva, Department of Pulmonology, Hospital de Santa Marta, Central Lisbon University Hospital, Portugal, E-mail: saracamposilva @gmail.com Received Date: 05 Feb 2020 Accepted Date: 05 Mar 2020 Published Date: 11 Mar 2020

Citation:

Silva SC, Caires N, Murinello N, Semedo L, Botelho A, Cardoso J. Post-Transplant Lymphoproliferative Disorder after Lung Transplantation: The Portuguese Experience. Clin Oncol. 2020; 5: 1687.

Copyright © 2020 Sara Campos Silva. This is an open access article distributed under the Creative Commons Attribution License, which permits unrestricted use, distribution, and reproduction in any medium, provided the original work is properly cited. Post-Transplant Lymphoproliferative Disorder (PTLD) is a serious, often fatal complication after solid organ transplantation [1,2]. Patient's age, transplanted organ, Epstein-Barr Virus (EBV) status of the donor and recipient before transplantation and the dosage of immunosuppression drugs are considered risk factors [1,2]. EBV is closely involved in the pathogenesis of PTLD, although it is important to notice that not all cases of PTLD are associated with EBV viral replication [3].

PTLD in the setting of LT has some specificity, such as a higher incidence when compared with transplantation of most other organs [4-6], a frequent involvement of the grafted lung [6], and the risk of dysfunction or loss of a vital graft if immunosuppression is importantly reduced [7].

The incidence of PTLD after LT varies among the studies but ranges around 4.2% to 10% [3]. Although PTLD may occur at any time after LT, the risk is higher within the first year and these patients with early onset PTLD seems to have a better prognosis than those who developed late onset disease [1,3].

Clinical presentation is highly variable, as well as its pathologic characteristics. PTLD can virtually affect any organ system and can present with nodal and extra nodal involvement [2,7,8]. The clinical presentation can vary from simple lymphoid hyperplasia to aggressive disease that closely resembles Non-Hodgkin Lymphomas (NHL) [8]. PTLD encompasses a wide spectrum of lymphoproliferative disorders [3]. Pathologically, there are two major subtypes of PTLD. Polymorphic PTLD is characterized morphologically by nuclear atypia, tumor necrosis and destruction of the underlying lymphoid architecture [3,8]. It is the most common type of PTLD and may occur at any time after transplantation [3]. Monomorphic PTLD is a sub-type of NHL that appears as homogeneous sheets of transformed, monoclonal B cells, often with cytogenetic abnormalities [9]. This type of PTLD is often seen several years after transplantation [3]. The etiologic factors that underlie these different sub-types, as well as the implications for differential therapy and survival are unknown [8].

Pt	Sex	Age at LT	Indication for LT	IS at diagnosis	LT-PTLD diagnosis (months)	Organs involved	Histology	CD20	EBV	CMV
1	М	63	IPF	TAC, AZA, Pred	62	BM	Poly	+	NA	-
2	F	23	ОВ	TAC, MMF, Pred	9	GI	Mono	+	+	-
3	F	20	BCNCF	TAC, Pred	8	Lung	Poly	+	+	+
4	М	55	COPD	TAC, Sir	41	Lung	Mono	+	+	-
5	М	56	Sarcoidosis	TAC, Pred	120	LN	Mono	+	NA	-

Table 1: Patients characteristics.

Pt: Patient; M: Male; F: Female; LT: Lung Transplant; IPF: Idiopathic Pulmonary Fibrosis; OB: Obliterans Bronchiolitis; BCNCF: Bronchiectasis Non-Cystic Fibrosis; COPD: Chronic Obstructive Pulmonary Disease; IS: Immunosuppression; Pred: Prednisone: TAC: Tacrolimus; MMF: Mycophenolate Mofetil; BM: Bone Marrow; GI: Gastrointestinal Tract; LN: Lymph Nodes; Poly: Polymorphic Morphology; Mono: Monomorphic Morphology; NA: Not Assessed; EBV status (determined by EBV-encoded RNA [EBER] transcripts/latent membrane protein-1) determined at the time of PTLD diagnosis; CMV: Cytomegalovirus status determined before lung transplant

Immunosuppression is one of the main risk factors for the development of PTLD [3]. Some reports showed that after cyclosporine introduction the incidence of PTLD increased and the same happens after introduction of Tacrolimus which was associated with a two-to-five-fold increase in the risk of developing PTLD [3,10]. Also, the use of Anti-Thymocyte Globulin (ATG) for prophylaxis against or treatment of acute rejection was associated with a three-to-four-fold increase in the incidence of PTLD [3]. The disease is closely related to the overall severity immunosuppression over time, so Reduction of Immunosuppression (RI) remains the cornerstone of treatment [8]. Rituximab has become the standard treatment for CD20-expressing tumors since it has significantly increased the response rate of therapy [11,12]. All these approaches however come with risks as a result of direct toxicity, as well as the risk of organ rejection that arises from RI [8].

Materials and Methods

The records of all lung transplant recipients diagnosed with PTLD between 2008 and 2018 at Hospital de Santa Marta-Centro Hospitalar Universitário Lisboa Central were reviewed.

The disease was confirmed in all patients by biopsy specimen. Most patients were sub-classified by histologic subtype as polymorphic, monomorphic, or non- classified morphology. Immunohistochemical staining for CD20 and *in situ* hybridization for EBV-Encoded RNA (EBER) was performed as indicated. Serum chemistries and Computed Tomography (CT) scans of the chest, abdomen, and pelvis were obtained in all patients. The disease was staged according to the Ann Arbor staging system. Repeat imaging was performed to monitor the clinical progression of the disease. SPSS' Statistics (version 24) was used to analyze all data collected.

Results

Characteristics of PTLD patients

Between February 2008 and November 2018, 193 patients underwent lung transplantation at Hospital de Santa Marta-Centro Hospitalar Universitário Lisboa Central and five (2.6%) of them developed PTLD. At the time of LT, the mean age was 43.4 years (range, 20 to 63 yrs). Three patients were male and two were female. Primary disease of these patients was idiopathic pulmonary fibrosis, obliterans bronchiolitis, bronquiectasias non-cystic fibrosis, chronic obstructive pulmonary disease and sarcoidosis. Single lung transplant was performed in two patients and double lung transplant in three patients. All patients had received induction immunosuppression with ATG and at the time of PTLD diagnosis they were at least with two different classes of immunosuppressive drugs: Prednisone (n=5), tacrolimus (n=5), sirolimus (n=1), mycophenolic acid

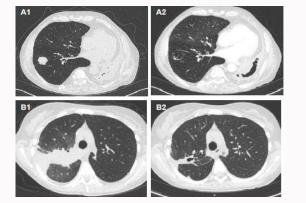

Figure 1: A1) and A2) Thoracic CT from a patient submitted to single left lung transplant due to COPD. This patient had some episodes of acute rejection with progression to chronic rejection. Some years after LT was detected a pulmonary mass within the native lung. After biopsy it was diagnosed as PTLD and the thoracic CT after treatment with RI and Rituximab showed a favorable response. B1) and B2) Thoracic CT from a patient submitted to double lung transplant due to BCNCF. During the first year after LT, it was identified with a large consolidation in the upper right lobe, which biopsy has confirmed being a PTLD. After RI and Rituximab the reduction of consolidation is evident.

(n=1) and azathioprine (n=1). One patient had had previously few episodes of acute rejection that required transient increases in immunosuppression.

The median time between LT and PTLD diagnosis was 41 months (range, 8-120 months). The diagnostic site of PTLD included bone marrow (n=1), gastrointestinal tract (n=1), native lung (n=1), transplanted lung (n=1) and lymphatic nodes (n=1). Ann Arbor staging classification was applied and two patients were in stage IB, one in stage IIB, and two in stage IVB. Clinical presentation was nonspecific, mainly presenting with fatigue (n=5), weight loss (n=3) and gastrointestinal symptoms (n=2). Characteristics of our PTLD patients are summarized in (Table 1).

Morphologic and immunophenotypic features

According to the WHO classification of lymphoid neoplasms, we identified three monomorphic and two polymorphic PTLD. The monomorphic cases were characterized by atypical larger lymphoid cells, and a spectrum of small lymphocytes was characteristic of polymorphic disease. All cases were B-cell lineage and expressed CD20.

EBV and CMV analysis

Before LT, all candidates are tested for EBV and CMV status. Three patients had EBV- VCA-IgG and anti-CMV-IgG positivity.

After the PTLD diagnosis, EBER-ISH was performed in all patients and was positive in four cases.

Outcome

At the time of PTLD diagnosis, all patients were submitted to reduction of immunosuppression at the lower acceptable levels. This included the suspension of anti-proliferative agents, the reduction in the dose of the calcineurin inhibitor and the maintenance of steroids doses. The first patient of this series was treated with chemotherapy according to the recommendations at that time, and died four months after the diagnosis due to infectious complications. The other four patients were treated with rituximab and had a good response being under surveillance with no signs of recurrence of the disease (Figure 1).

Discussion

Solid organ transplantation is a well-known risk factor for malignancy, possibly due to immunosuppression. PTLD remains a rare, but a well-recognized complication after lung transplant with a higher incidence when compared with other solid organs.

We describe the results of our experience with this small series of cases. We had a very heterogeneous sample of PTLD patients, with an incidence lower than described in the other series. Although the association between EBV infection and the risk to develop PTLD its well described, we did not find any differences to the risk of PTLD regarding to the EBV status before LT. We had a trend toward late occurrence that did not influence the final outcome. However, our data should highlight the importance of a careful monitoring of these patients, since it's established that the prognosis is better for earlier stages. Reduction of immunosuppression is the cornerstone of the treatment, and it may be sufficient for disease remission for most cases of early stages [13-15]. Rituximab with reduction of immunosuppression is the standard approach, being chemotherapy reserved for non-responding cases. Our experience shows a very good response with this approach, since all patients treated with rituximab persist with no signs of recurrence.

In summary, our series report points some important issues. It gives more information about this rare disease that can present with a variable clinical scenario. Since the prognosis is better for early stages, it is important to be aware of this disease and systematically screen these patients for it. Finally, more research in treatment approaches is needed and should continue to be explored to ensure new diagnostic techniques and management tools.

References

 Chang YS, Kim Y, Kim DY, Kim HJ, Ahn CM, Lee DY, et al. Two cases of Post Transplant Lymphorpoliferative Disorder in Lung Transplant Recipients. Korean J Intern Med. 2004;19(4):276-81.

- Ramalingam P, Rybicki L, Smith SD, Abrahams NA, Tubbs RR, Pettay J, et al. Posttransplant Lymphoproliferative Disorders in Lung Transplant Patients: The Cleveland Clinic Experience. Mod Pathol. 2002;15(6):647-56.
- Taylor AL, Marcus R, Bradley JA. Post-transplant lymphoproliferative disorders (PTLD) after solid organ transplantation. Crit Rev Oncol Hematol. 2005;56(1):155-67.
- Montpréville VT, Pavec LJ, Ladurie FLR, Crutu A, Mussot S, Fabre D, et al. Lymphoproliferative disorders after lung transplantation: Clinicopathological characterization of 16 cases with identification of very-late-onset forms. Respiration. 2015;90(6):451-9.
- 5. Swerdlow SH, Campos E, Harris NL, Jaffe ES, Pileri SA, Stein H, et al. WHO classification of tumors of hematopoietic and lymphoid tissue. IARC. 2008.
- Bakker NA, van Imhoff GW, Verschuuren EA, van Son WJ, Homan van der Heide JJ, Veeger NJ, et al. Early onset post-transplant lymphoproliferative disease is associated with allograft localization. Clin Transplant. 2005;19(3):327-34.
- Muchtar E, Kramer MR, Vidal L, Ram R, Gurion R, Rosenblat Y, et al. Posttransplantation lymphorpoliferative disorder in lung transplant recipients: A 15-year single institution experience. Transplantation. 2013;96(7):657-63.
- Kremer BE, Reshef R, Misleh JG, Christie JD, Ahya VN, Blumenthal NP. Post-transplant lymphoproliferative disorder after lung transplantation: A review of 35 cases. J Heart Lung Transplant. 2012;31(3):296-304.
- Loren AW, Tsai DE. Post-transplant lymphoproliferative disorder. Clin Chest Med. 2005;26(4):631-45.
- Opelz G, Dohler B. Lymphomas after solid organ transplantation: a collaborative transplant study report. Am J Transplant. 2004;4(2):222-30.
- 11. Blaes AH, Peterson BA, Bartlett N, Dunn DL, Morrison VA. Rituximab therapy is effective for posttransplant lymphoproliferative disorders after solid organ transplantation: results of a phase II trial. Cancer. 2005;104(8):1661-7.
- 12. Knoop C, Kentos A, Remmelink M, Garbar C, Goldman S, Feremans W, et al. Post-transplant lymphoproliferative disorders after lung transplantation: First-line treatment with rituximab may induce complete remission. Clin Transplant. 2006;20(2):179-87.
- Al-Mansour Z, Nelson BP, Evens AM. Post-Transplant Lymphoproliferative Disease (PTLD): Risk factors, diagnosis, and current treatment strategies. Curr Hematol Malig Rep. 2013;8(3):173-83.
- Neuringer PI. Posttransplant lymphoporliferative disease after lung transplantation. Clin Dev Immunol. 2013;2013:430209.
- Parker A, Bowles K, Bradley JA, Emery V, Featherstone C, Gupte G, et al. Diagnosis of post-transplant lymphoproliferative disorder in solid organ transplant recipients-BCSH and BTS Guidelines. Br J Haematol. 2010;149(5):675-92.